Malignant Gastric Glomus Tumor: A Case Report and Literature Review of a Rare Entity

Shaesta Zaidi* and Maha Arafah

Department of Histopathology, King Saud University, Riyadh, Saudi Arabia

ARTICLE INFO

Article history:

Received: 22 December 2014 Accepted: 24 May 2015

Online:

DOI 10.5001/omj.2016.11

Keywords:

Glomus Tumor; Tumors; Stomach.

ABSTRACT

A glomus tumor is a mesenchymal neoplasm that usually develops in the peripheral soft tissue, especially in the distal part of the extremities. The subungual zones of the fingers and toes are the most frequent sites of observation. The majority of glomus tumors are entirely benign, and the malignant counterparts are very rare, especially those arising in the visceral organs. We report a case of an extremely rare malignant glomus tumor arising in the stomach of a 53-year-old female admitted to the King Khalid University Hospital, Saudi Arabia. The patient reported a four-month history of pain and fullness in the left hypochondrium. She underwent laparotomy and resection of the gastric mass. The mass was analysed by histopathology. Based on the pathological findings of large tumor size, nuclear atypia, increased mitotic rate, atypical mitosis, the presence of necrosis, and characteristic immunohistochemistry the diagnosis of malignant glomus tumor was rendered. Ultrastructural study confirmed the diagnosis. The patient is well and continues regular follow-up.

glomus tumor is a mesenchymal tumor composed of modified smooth muscle cells representing a neoplastic counterpart of the perivascular glomus bodies. Although the usual location of glomus tumor is either the dermis or subcutis of the extremities, it can also occur infrequently in internal organs such as the mediastinum, lung, trachea, stomach, renal pelvis, cecum, and ovary. Gastric glomus tumors are rare and mostly benign. Malignant variants of glomus tumors account for 1% of all glomus tumor cases. Here we report one such rare case of malignant glomus tumor of the stomach in an adult female patient.

CASE REPORT

A 53-year-old female was admitted to King Khalid University Hospital with a four-month history of fullness and pain in the left hypochondrium, which was aggravated by meals and deep breathing. She had a history of anorexia and weight loss. Her laboratory investigations were all within normal range. A gastrofibroscopy test revealed a well-circumscribed elevated lesion located in the gastric fundus. A computed tomography scan of the abdomen demonstrated a large, well-defined, cystic lesion, measuring 97 × 88 × 11 mm in close relation

to the left lateral wall of the stomach. The lesion had a thick enhancing wall with thick peripheral internal septations [Figure 1]. The patient underwent laparotomy and resection of the gastric mass.

Grossly, the tumor measured 10 cm in maximum dimension, was cystic and had a smooth outer surface and was attached to part of the stomach. The cut section was multicystic and filled with hemorrhagic fluid [Figure 2]. Microscopically, the tumor showed submucosal infiltration by solid sheets of round cells having a nodular pattern of growth, separated by streaks of smooth muscle and fibrous bands. The neoplastic cells were uniform with round nucleus, clear to eosinophilic cytoplasm, and a distinct cell border separated by a dilated vascular channel lined with flat endothelium [Figure 3a]. Also, there were areas showing increased cellularity, nuclear atypia, nuclear overlapping, and cuffing of vascular channels by these atypical cells [Figure 3b]. The mitotic count in these areas was approximately 10/50 high-power field (HPF) with the presence of atypical mitosis. There were areas of necrosis. The proliferative index (Ki-67) in cellular areas was 15% [Figure 4a].

Immunohistochemically, the tumor cells were stained positive for alpha smooth muscle actin [Figure 4b], h-caldesmon [Figure 4c], vimentin [Figure 4d], pericellular net-like positivity for collagen type IV [Figure 4e], and focal perinuclear dot-like positivity

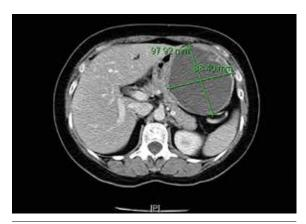

Figure 1: Computed tomography scan of the abdomen showing a well-defined cystic mass in the subdiaphragmatic region in close contact with the lateral wall of the stomach, and with thick internal septations.

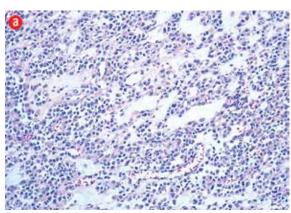

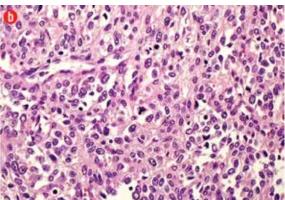

Figure 3: (a) Hematoxylin and eosin staining. Branching vascular channels separated by stroma containing glomus cells in nests, aggregates. The tumor cells are uniform, round, sharply demarcated, with distinct cell borders, arranged around prominent, dilated vascular channels, magnification = $200 \times$. (b) Areas showing overall maintenance of architecture, but with malignant appearing round cells showing increased cellularity, pleomorphism, prominent nucleoli, and atypical mitosis, magnification = $400 \times$.

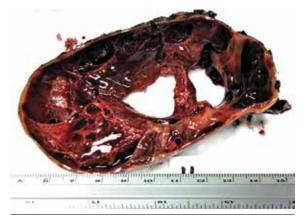

Figure 2: Gross cut section of the mass attached to the wall of the stomach. The mass was multicystic and measured $10 \times 9 \times 7.5$ cm.

for synaptophysin [Figure 4f]. The tumor cells were negative for CD117, CD34, cytokeratin, HMB-45, S-100, desmin, and chromogranin.

Based on the pathological findings of large tumor size, nuclear atypia, increased mitotic rate, atypical mitosis, the presence of necrosis, and characteristic immunohistochemistry, the diagnosis of malignant glomus tumor was rendered. Tissue from the paraffin block was retrieved for ultrastructural study to confirm the diagnosis. The electron microscopy showed tumor cells invaded by dense basal lamina and perinuclear myofilaments [Figure 5] supporting the diagnosis of malignant glomus tumor.

The patient continues regular follow-up, and there was no evidence of recurrence 15 months after the resection of her gastric mass.

DISCUSSION

A visceral glomus tumor is a rare entity and may be discovered in the stomach, precoccygeal soft tissue, bone, nerve, lung, and mediastinum, with the stomach being most frequently involved.² Gastric glomus tumors share similar histopathological features as the peripheral counterpart. However, the visceral glomus tumor usually does not show any clinical symptoms because of the relative larger space for the growth of the tumors, especially in the early stages, compared to the narrow tissue space for the glomus tumor in the extremities.⁵

Although most glomus tumors are characteristically benign and are not known to metastasize, there are rare examples of glomus tumors appearing malignant based on histological features such as nuclear atypia, necrosis, and mitotic

Table 1: Summary of the cases of malignant gastric glomus tumors reported in the literature.

Reference/ year	Total No. of cases	Sex	Average age (years)	Average size of tumor (cm)	Distant metastasis	Time to metastasis
Folpe et al ⁴ /2001	1	M	69	8.5	Liver	Three years
Miettinen et al ² /2002	1	M	69	6.5	Liver	30 months
Lee et al ⁷ /2009	2	M and F	65 and 63	3 and 9	Kidney, brain, and liver	Presentation
Bray et al ¹⁰ /2009	1	M	58	11	Skin	Six years
Song et al ¹¹ /2010	1	F	65	3	Kidney and brain	Presentation
Teng L et al12/2012	1	F	43	2.5	-	-
Teng TH et al ¹³ /2012	1	F	66	5.4	-	-
Abu-Zaid et al ¹⁴ /2013	1	F	29	14	-	-
Present case	1	F	53	10	-	-

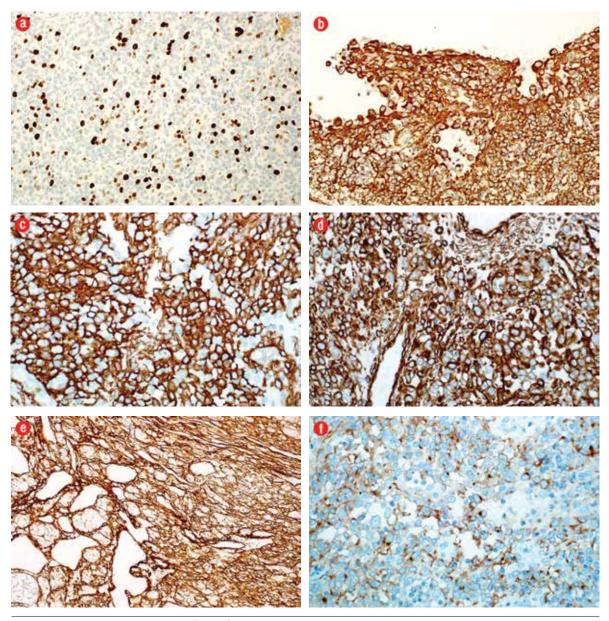

Figure 4: (a) Proliferative index (Ki-67) is approximately 15% in the cellular areas, magnification = $200 \times$. Cells stained positively for **(b)** alpha smooth muscle actin, **(c)** h-caldesmon, **(d)** vimentin, **(e)** collagen type IV, and **(f)** synaptophysin. Magnification of b, c, d, f = $400 \times$. Magnification of e = $200 \times$.



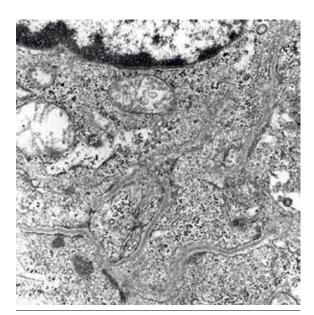

Figure 5: Electron microscopy showing tumor cells invaded by dense basal lamina and perinuclear myofilaments. Magnification = $12,000 \times$.

activity. Criteria have been suggested by Folpe et al,⁴ for defining malignancy in glomus tumors and estimating the risk of recurrence and metastasis. These include deep location, size >20 mm, atypical mitotic figures, the combination of moderate to high nuclear grade, and mitotic activity of more than five mitoses per 50 (HPF).

The authors of a study conducted in 2002 noted a much more favorable prognosis for internal malignant glomus tumors compared to those found at the deep peripheral sites.² Therefore, they suggested that the criterion 'deep location' does not apply to these gastric glomus tumors with bad prognosis and, consequently, should not be used in the same way as for peripheral tumors. Additionally, they concluded that a size of 5 cm is a more appropriate indicator of malignancy because a gastric glomus tumor of that size has a higher potential for metastasis.

Immunohistochemically, glomus tumors of all types (benign and malignant) are positive for alpha smooth muscle actin, h-caldesmon, vimentin, and collagen IV, and show focal dot-like positivity with synaptophysin. They are negative for CD34, CD117, S100, and cytokines.⁶⁻⁹

Gastrointestinal glomus tumors are histologically and immunophenotypically entirely comparable with the tumors of peripheral soft tissues except focal perinuclear dot-like positivity for synaptophysin, which is commonly seen in gastric glomus tumors.² To date, only nine cases of malignant glomus tumors

of the stomach have been reported in the English-language literature [Table 1].^{2,4,7,10–14} All these tumors fulfilled the histological criteria proposed by Folpe et al,⁴ for a malignant glomus tumor. Of these nine cases of malignant gastric glomus tumors, six cases have been documented to metastasize to the liver, brain, kidney, and skin.

CONCLUSION

Glomus tumor should be considered as one of the differential diagnoses when a patient presents with a gastric lesion. Even though the majority of gastric glomus tumors are considered benign, the possibility of a malignant glomus tumor, although very rare, should not be overlooked. Careful histological examination of the excised lesion is fundamental for determining the definitive diagnosis. Wide surgical resection is usually curative and remains the mainstay of treatment. Careful long-term follow-up is recommended as the tumor may recur locally or may even rarely metastasize distally.

Disclosure

The authors declared no conflicts of interest.

REFERENCE

- Herawi M, Parwani AV, Edlow D, Smolev JK, Epstein JI. Glomus tumor of renal pelvis: a case report and review of the literature. Hum Pathol 2005 Mar; 36(3):299–302.
- Miettinen M, Paal E, Lasota J, Sobin LH. Gastrointestinal glomus tumors: a clinicopathologic, im-munohistochemical, and molecular genetic study of 32 cases. Am J Surg Pathol 2002 Mar;26(3):301–311.
- Silver SA, Tavassoli FA. Glomus tumor arising in a mature teratoma of the ovary: report of a case simulating a metastasis from cervical squamous carcinoma. Arch Pathol Lab Med 2000 Sep;124(9):1373–1375.
- Folpe AL, Fanburg-Smith JC, Miettinen M, Weiss SW. Atypical and malignant glomus tumors: anal-ysis of 52 cases, with a proposal for the reclassification of glomus tumors. Am J Surg Pathol 2001 Jan;25(1):1–12.
- Kang G, Park HJ, Kim JY, Choi D, Min BH, Lee JH, et al. Glomus tumor of the stomach: a clinico-pathologic analysis of 10 cases and review of the literature. Gut Liver 2012 Jan;6(1):52–57.
- Xu XD, Lu XH, Ye GX, Hu XR. Immunohistochemical analysis and biological behaviour of gastric glomus tumours: a case report and review of the literature. J Int Med Res 2010 Jul-Aug;38(4):1539–1546.
- Lee H, Choi YS, Oh SC, Park JJ, Kim CW, Kim HK, et al. Malignant Glomus Tumors of the Stomach - A Report of 2 Cases with Multiple Metastases. Korean J Pathol 2009;43:358–563.
- 8. Chen KB, Chen L. Glomus tumor in the stomach: A case report and review of the literature. Oncol Lett 2014 Jun;7(6):1790–1792.
- Fang HQ, Yang J, Zhang FF, Cui Y, Han AJ. Clinicopathological features of gastric glomus tumor. World

- J Gastroenterol 2010 Sep;16(36):4616-4620.
- 10. Bray AP, Wong NA, Narayan S. Cutaneous metastasis from gastric glomus tumour. Clin Exp Derma-tol 2009 Dec;34(8):e719–e721.
- 11. Song SE, Lee CH, Kim KA, Lee HJ, Park CM. Malignant glomus tumor of the stomach with multior-gan metastases: report of a case. Surg Today 2010 Jul;40(7):662–667.
- 12. Teng L, Ke C, Yan M, Hou W, Tian D. Atypical glomus
- tumor of the body of stomach: a case report and review of literature. Chinese-German J Clin Oncol 2012 Nov;11(11):668–671.
- 13. Teng TH, Huang SH, Liang CW. Malignant gastric glomus tumour mimicking GIST. Pathology 2012 Apr;44(3):261–263.
- 14. Abu-Zaid A, Azzam A, Amin T, Mohammed S. Malignant glomus tumor (glomangiosarcoma) of in-testinal ileum: a rare case report. Case Rep Pathol. 2013;2013:305321.

